How well does an oral examination detect periodontal disease?



Oyvid Tangin http://scienceboom.com/301/amazing-stripped-iceburg-photographs.htm

A.E. Bauer, J.L. Stella, M. Lemmons, C.C. Croney

Canine Welfare Symposium May 19, 2017

Purdue University is an equal access/equal opportunity/affirmative action university

If you have trouble accessing this document because of a disability, please contact Media Instructional and Information Technology at miit@purdue.edu



February is National Pet Dental Health Month

MOST DENTAL DISEASE OCCURS BELOW THE GUM LINE, WHERE IT'S HARD TO SEE.

Most dermal disease occurs below the gumilier, where you can't see it. Start a discussion with your veterinarian today about your per's onal beath.

avma.org/pardental.



Getty images https://www.todoestudo.com.br/quimica/densidade-da-agua

Stage 0

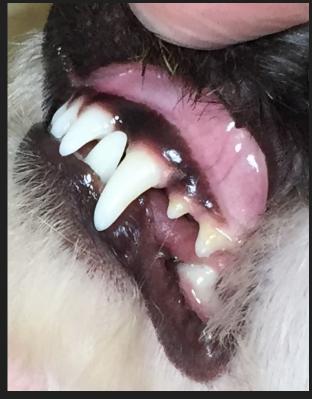

No plaque or calculus Normal gums

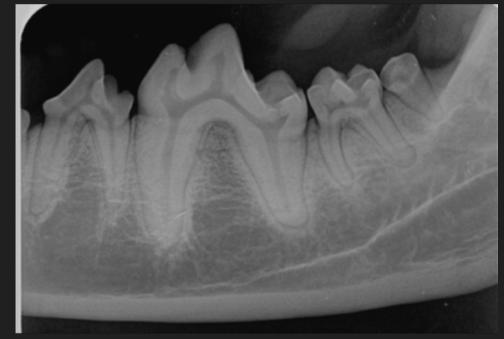

http://www.toothvet.ca/services.html

No bone loss

Stage I

Mild amount of plaque Gums are mildly red

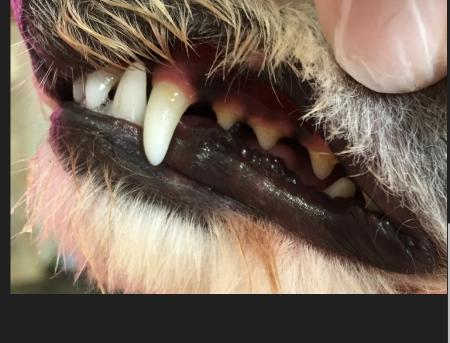

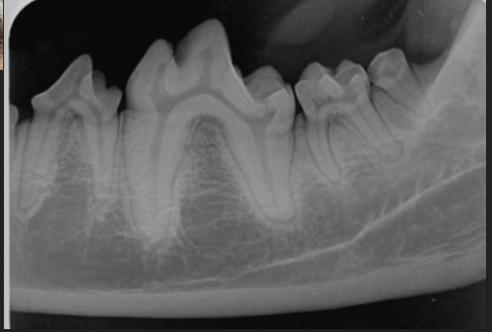

No bone loss Reversible

http://www.toothvet.ca/services.html

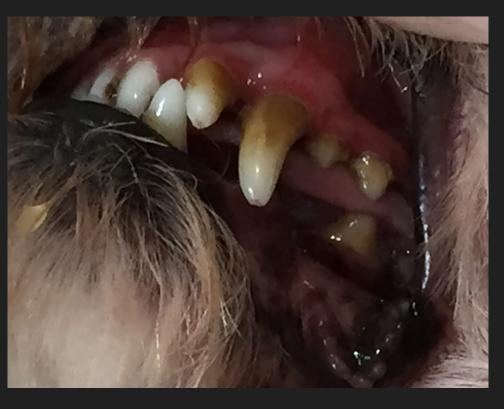

Stage II

Moderate amount of plaque Redness and swelling of the gums

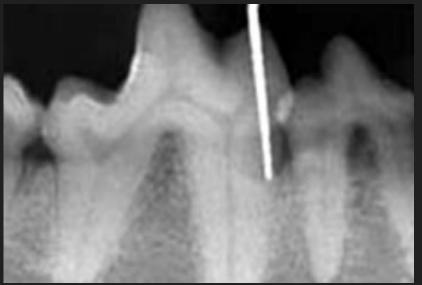

http://www.oralatp.com/?p=53#pd_2

Bone loss of 0-25%

Irreversible

Stage III

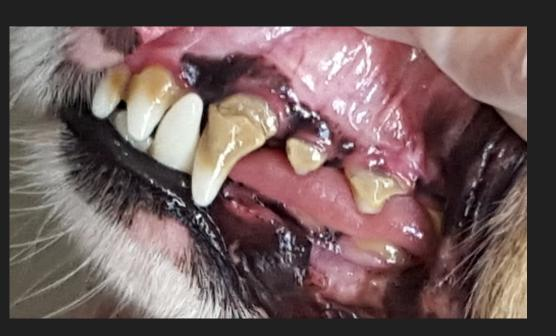

Tartar is present
Gums are pulling back
from the teeth (receding)
or enlarging (hyperplastic)

Bone loss of 25-50%

Irreversible

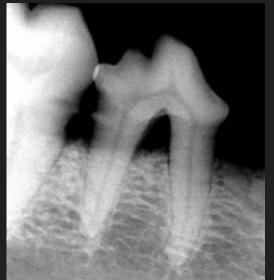

http://www.oralatp.com/?p=53#pd_2

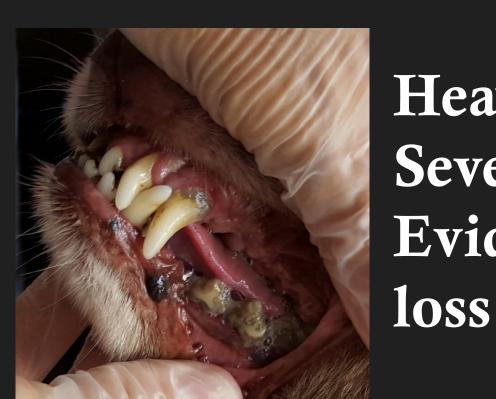

Stage IV

Heavy tartar Severe inflammation of the gums Evidence of infection or tooth

Greater than 50% bone loss

Irreversible

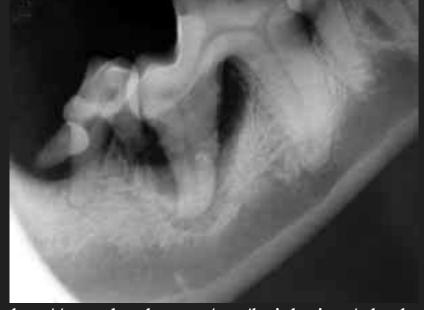

http://www.dentalvet.com/vets/basicdentistry/whywhenhow_radiology.htm

How well de

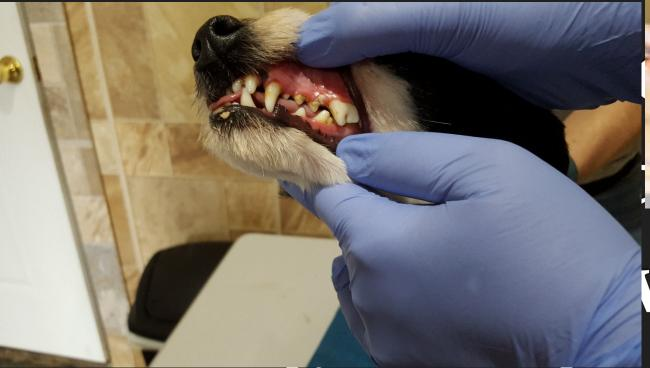

radiographs under ane

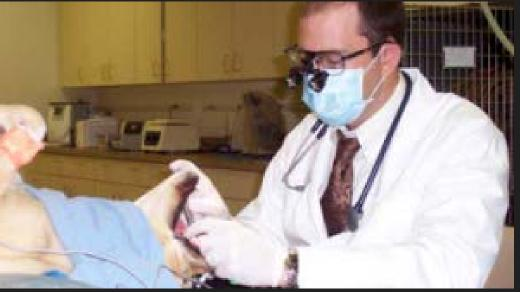

http://avdc.org/AFD/what-is-a-professional-veterinary-dental-cleaning/

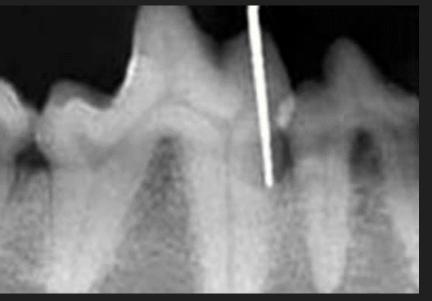

http://www.oralatp.com/?p=53#pd_2

Materials and Methods

- 2 raters with clinical experience
- ****** 89 client owned dogs from 3 veterinary facilities
 - ♦ Evaluated by the rater(s) prior to anesthesia
 - **⋄Categorized by the attending veterinarian** after anesthetic examination and radiographs

Results

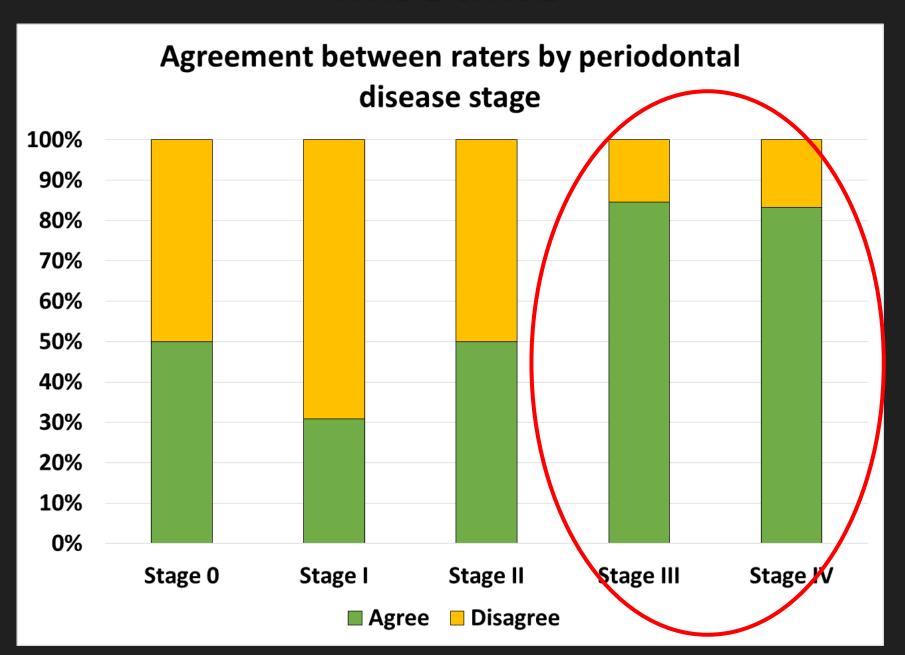

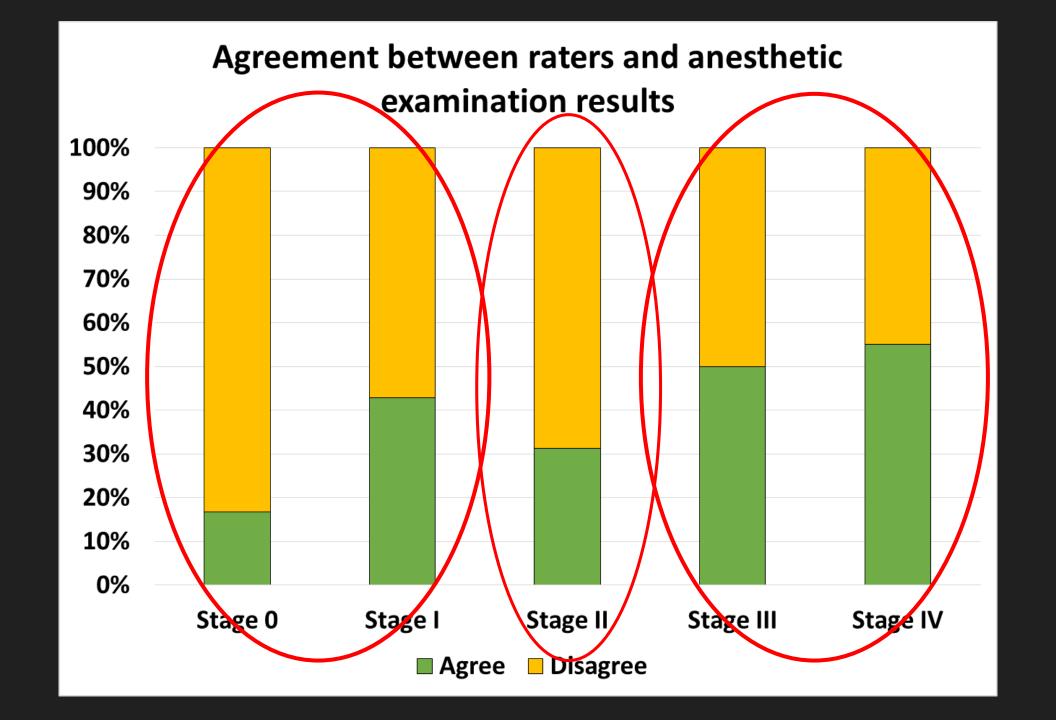

Discussion

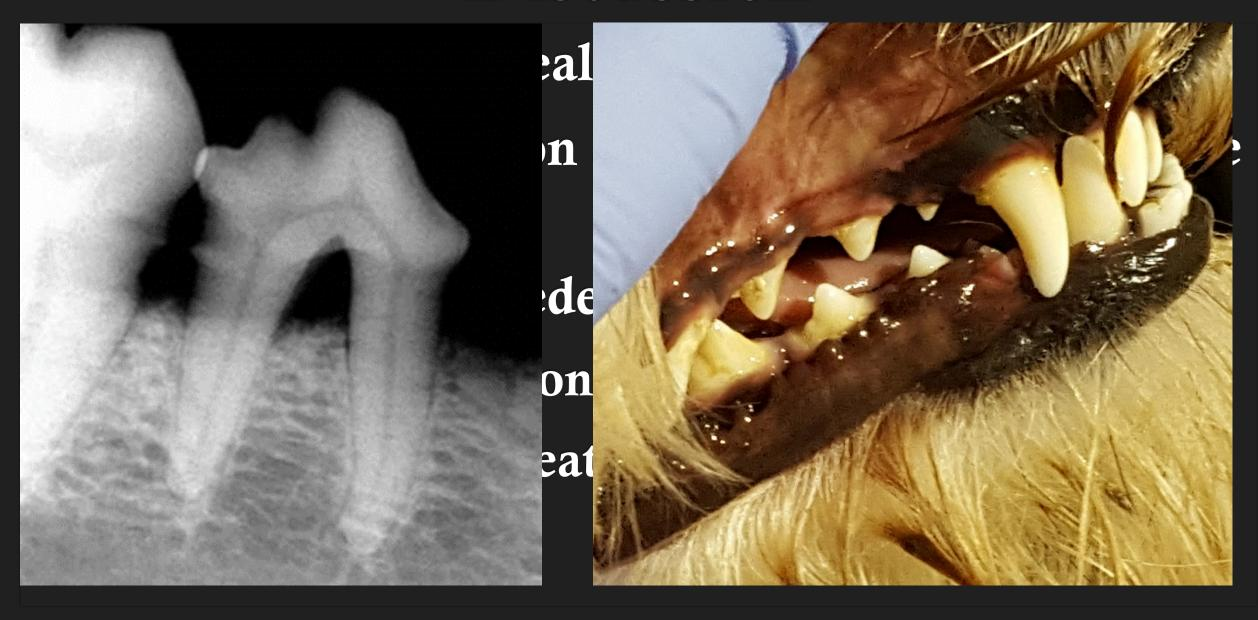

Recommendations

Flip the lip

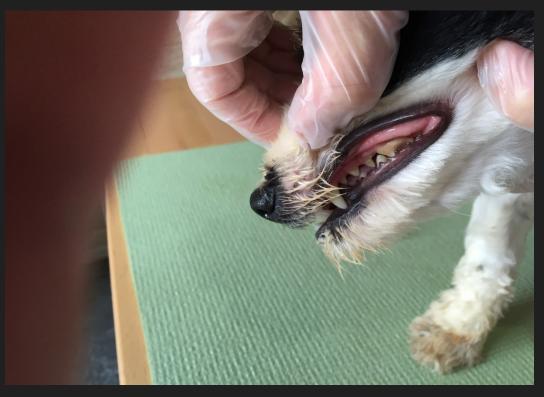

Think beneath the surface



http://www.scubadiving.com/explore-best-kept-secret-dive-spots-around-globe

Recommendations

Stage 0 or I monitor for progression

⋄Focus on preventive care

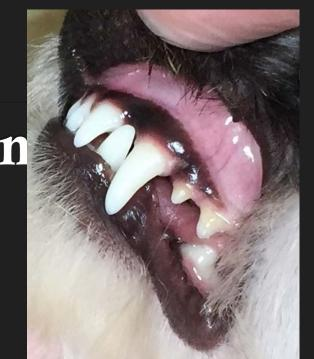

Stage II needs veterinary evaluation

♦Bone loss is not reversible, but further bone loss can be prevented

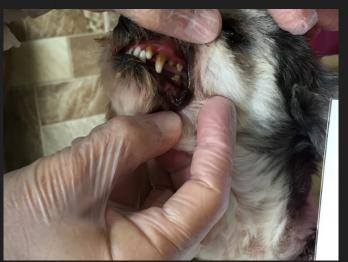

Stage III or IV need veterinary care as soon as possible

♦Pain management

Disease in other parts of the body

Glickman, et al., 2011; Lemmons, 2009

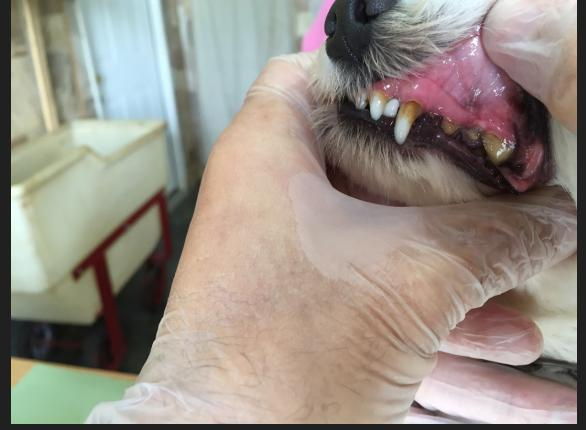

Reproductive consequences



Acknowledgements:

Mr. Levi Graber

Participating commercial breeders Participating veterinary facilities:

> MedVet Indianapolis **Purdue University Community Practice** Wea Animal Hospital

Croney Lab members:

Linda Hendrickson

Andrew Pietraniec

Mikayla Small

Lynda Mugenda

Lindsay Fisher

The families of all participating dogs Purdue University Clinical Trials

> **Becky Bierman** Dr. Gert Breur

WPA PFI

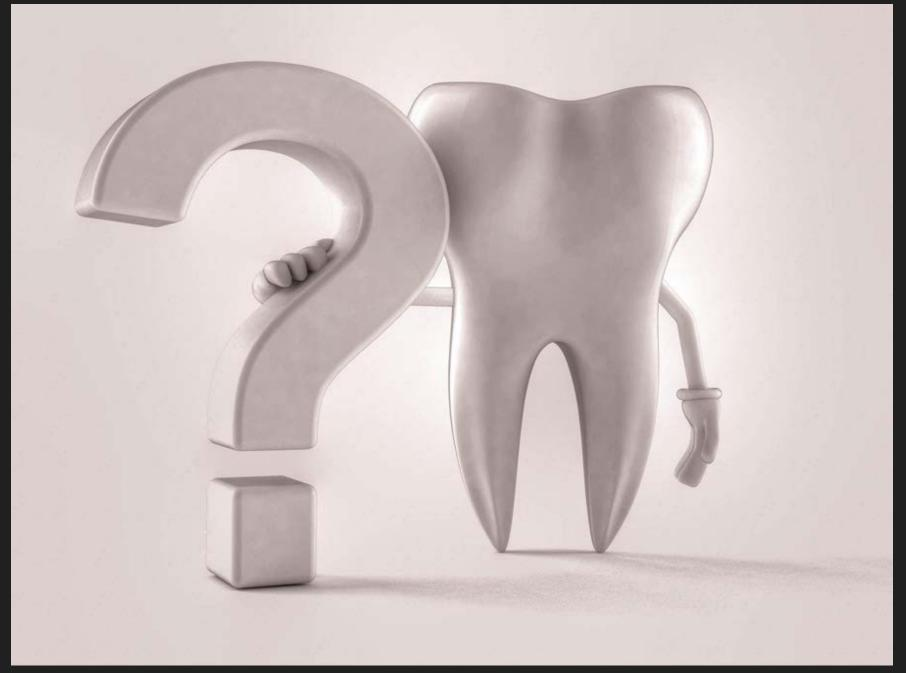

http://www.mouthparts.com/facts-about-your-teeth-and-mouth/